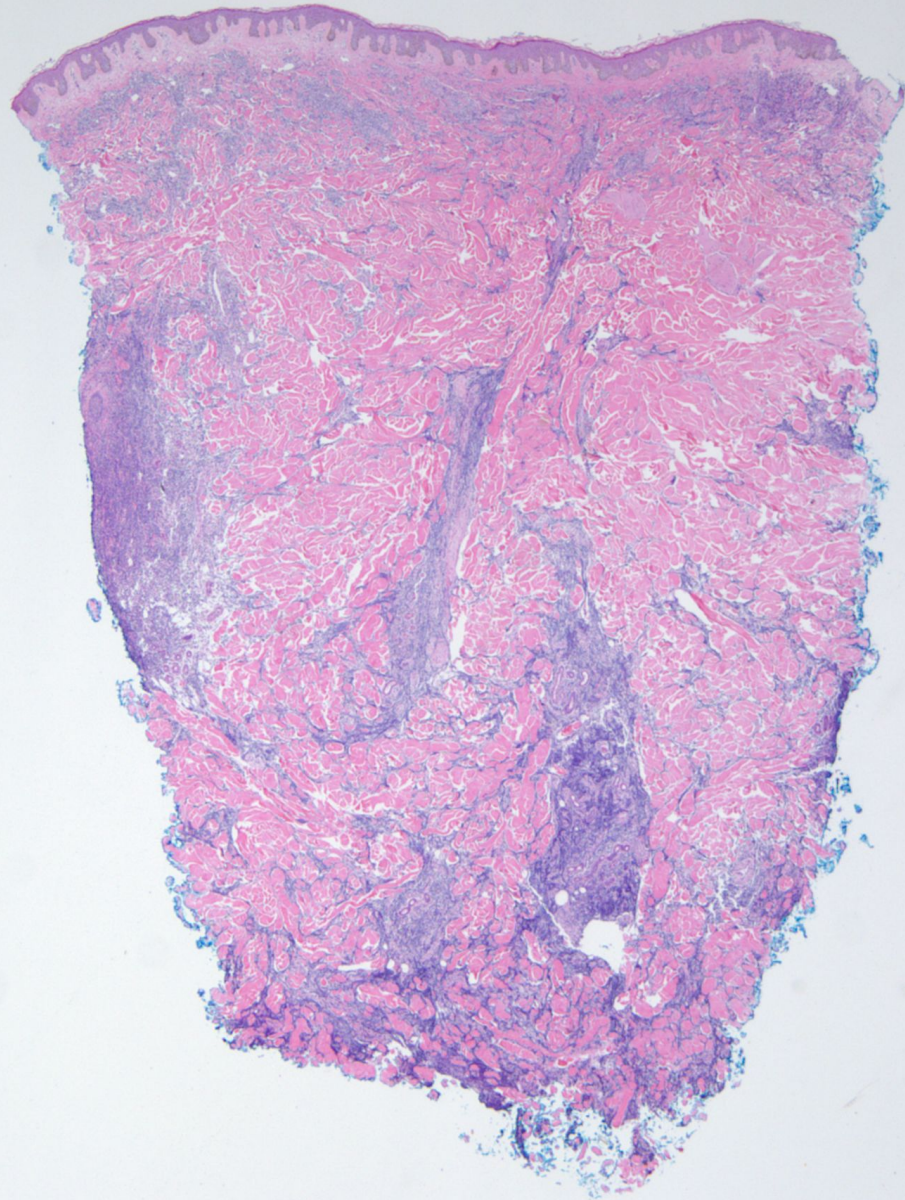
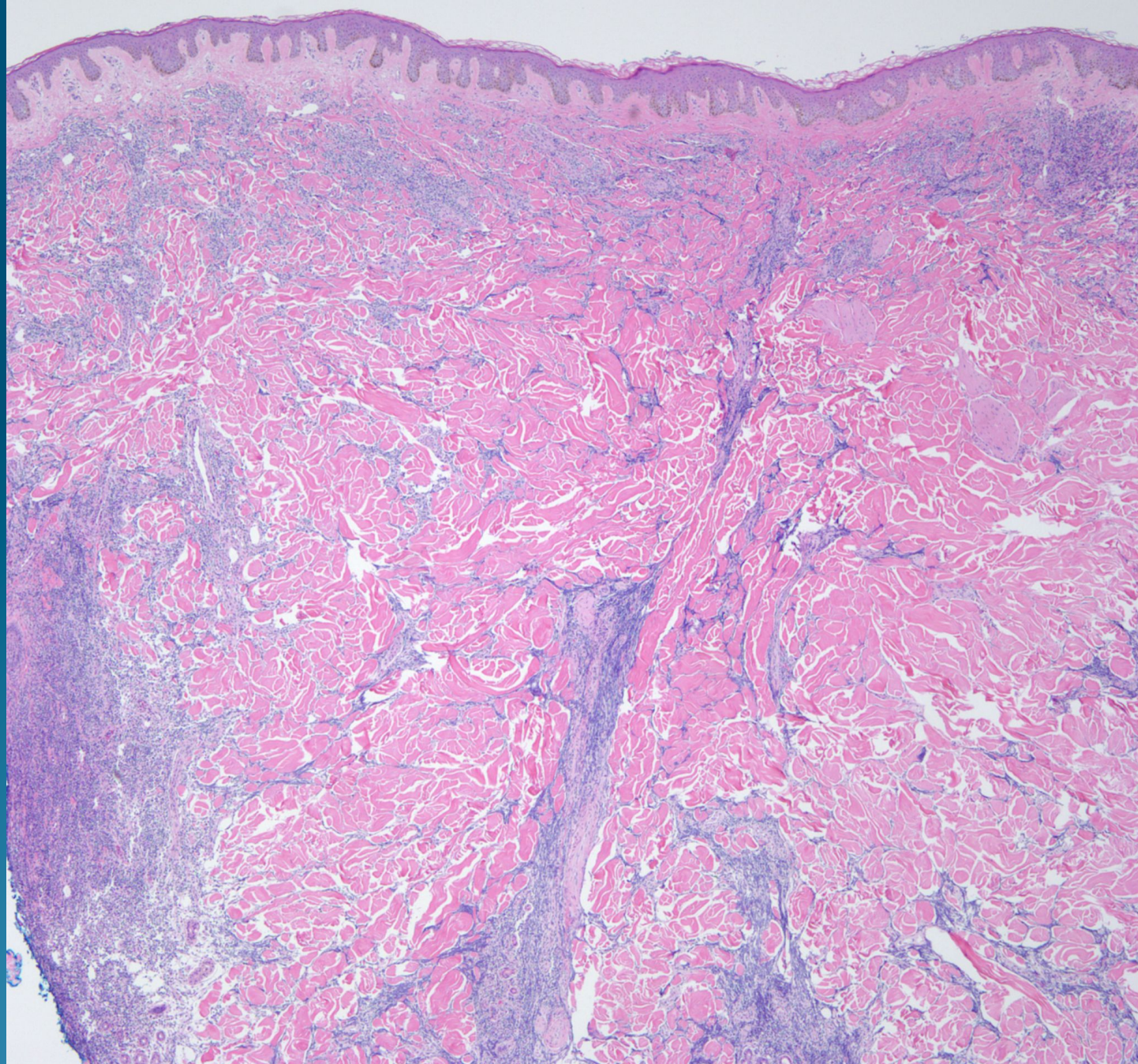
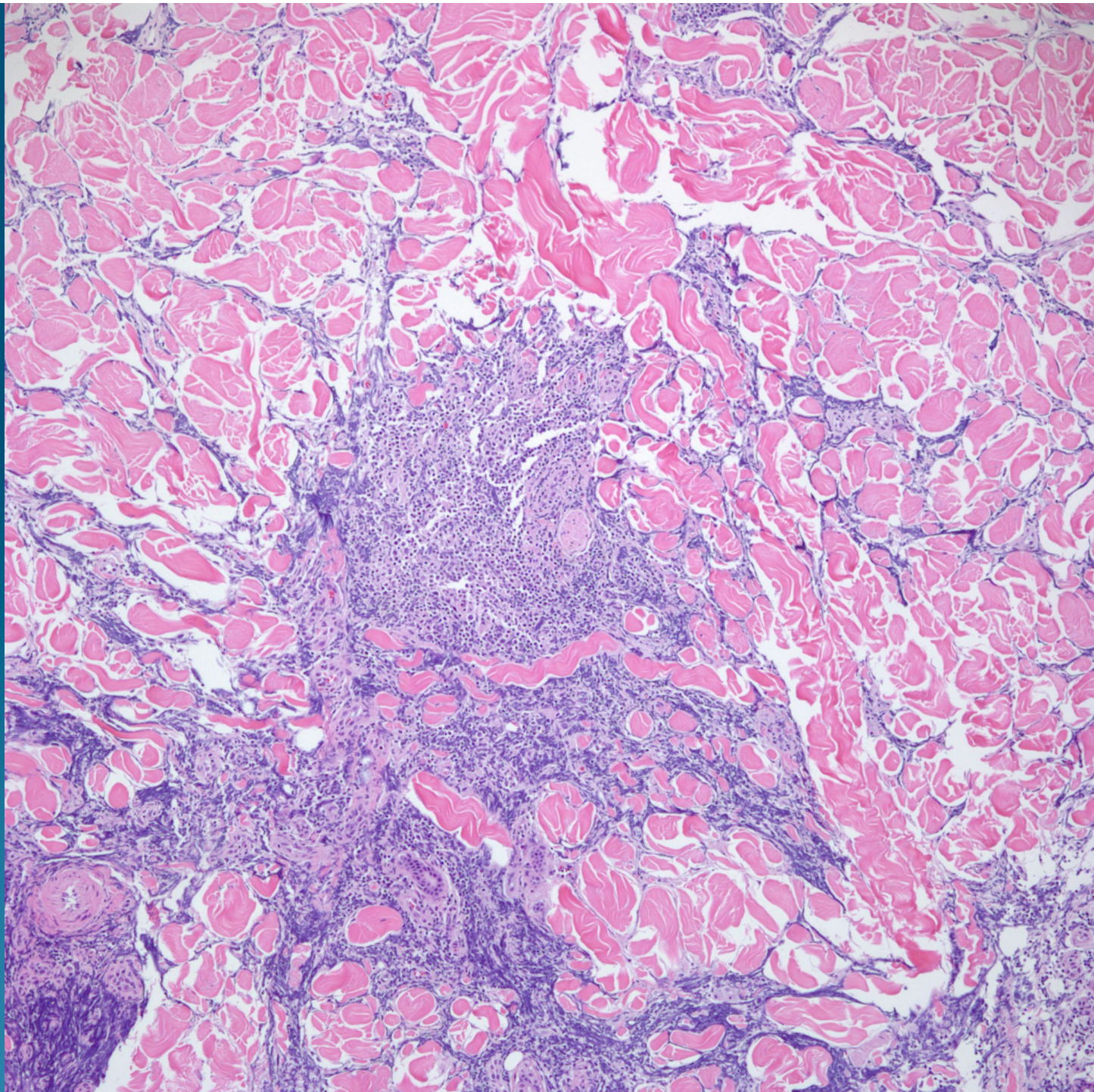
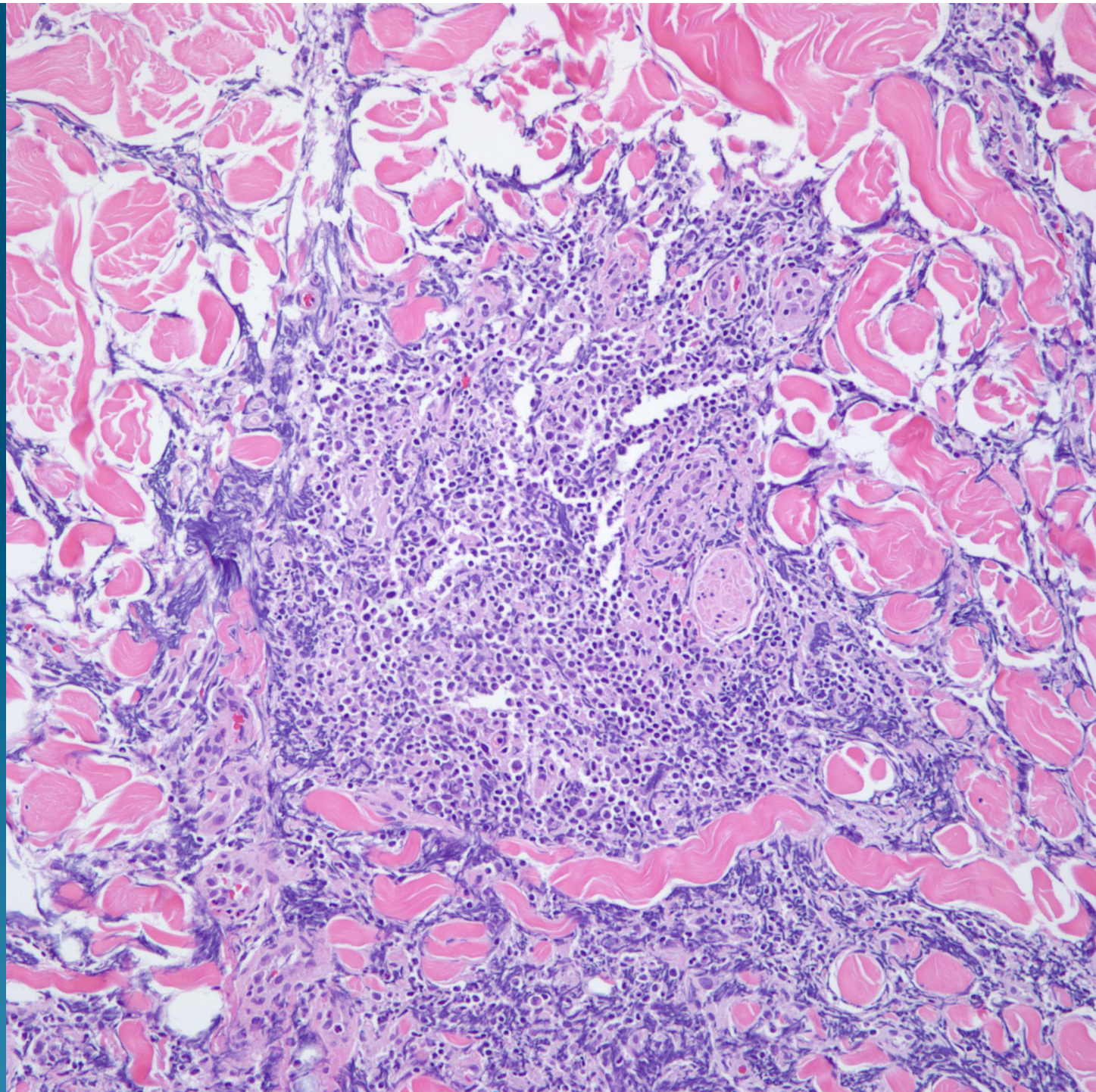
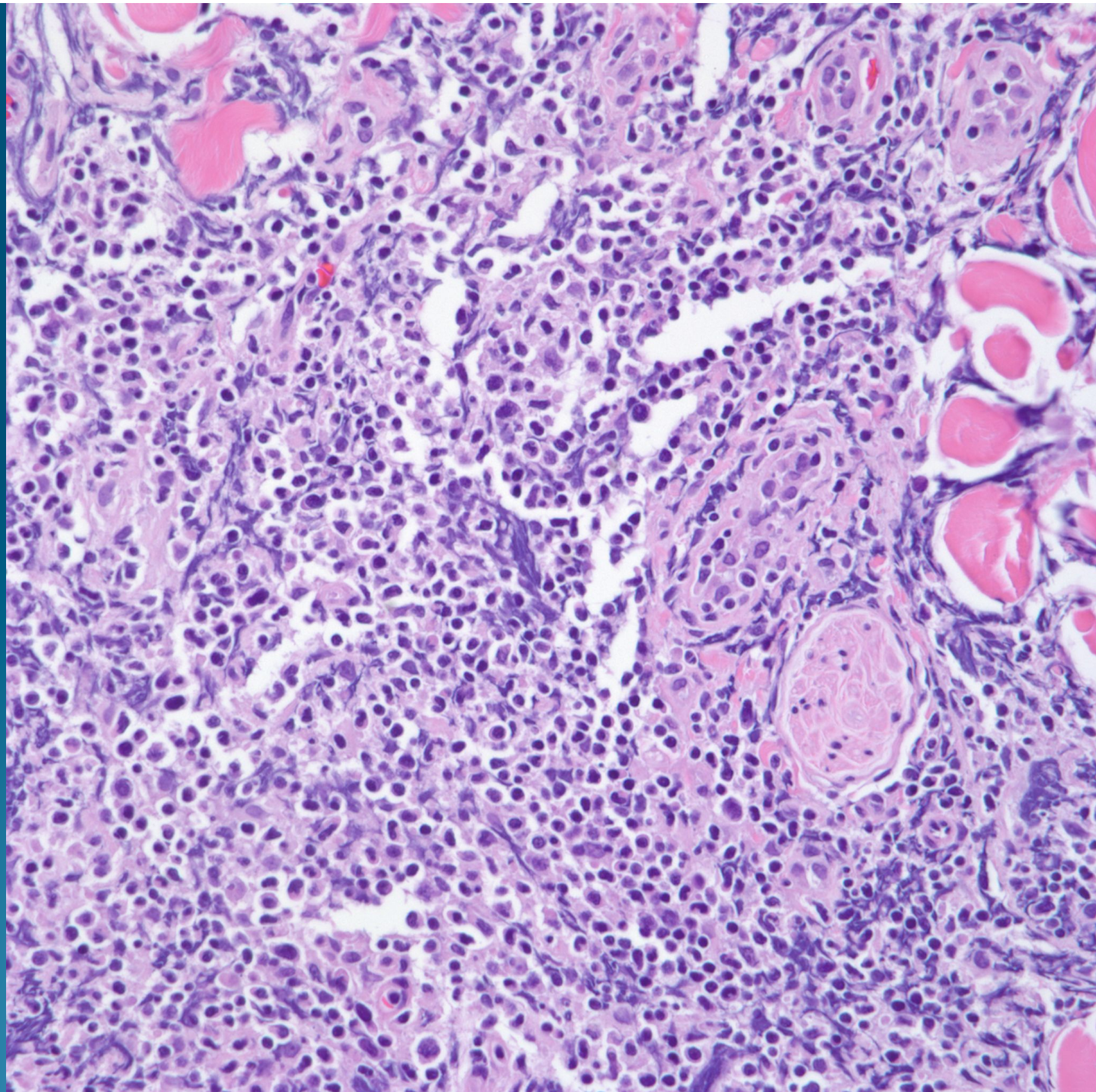




CD 20



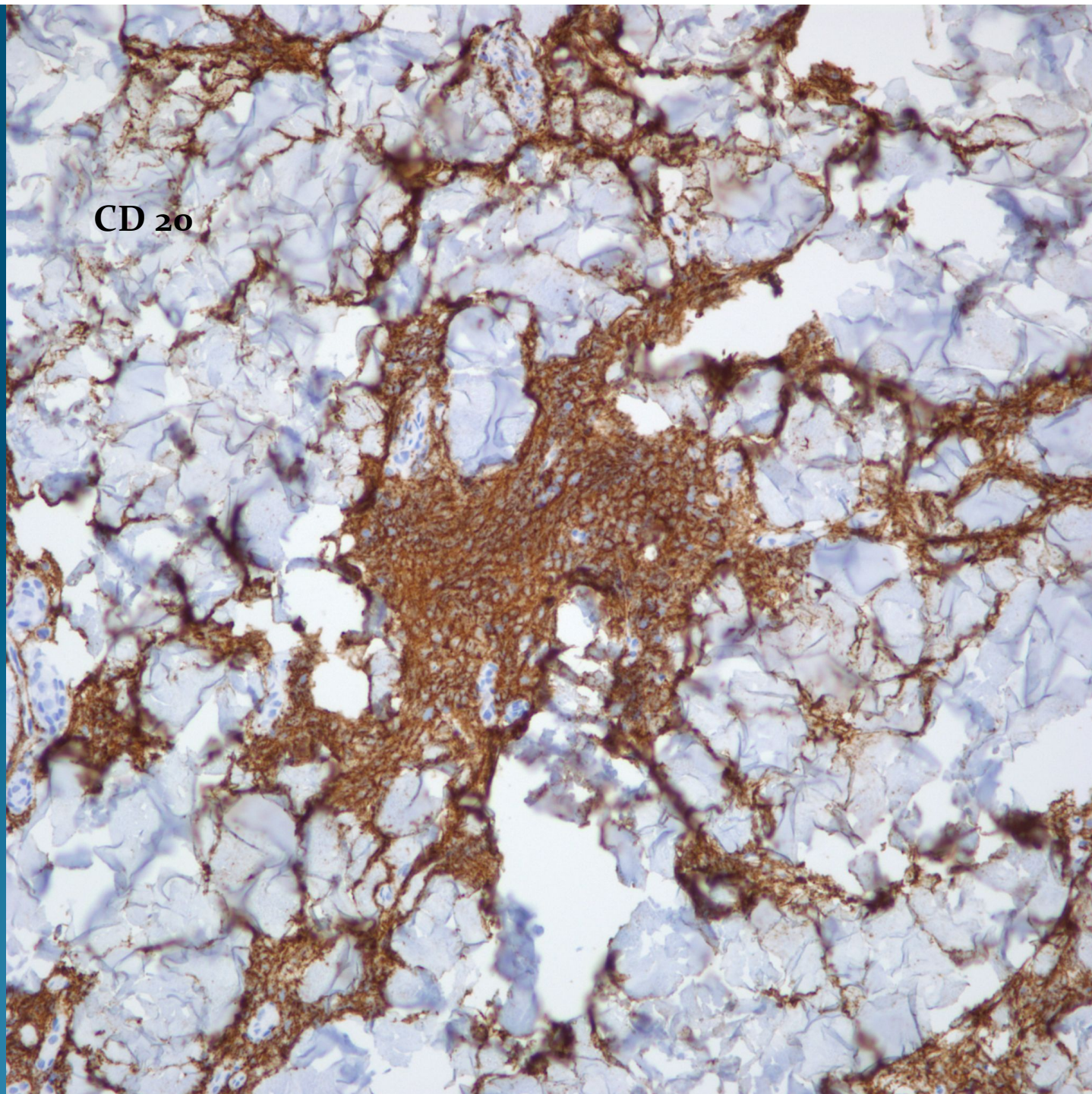

Cutaneous B-cell Lymphoma
Follicle Center Cell Type
Low Grade

Grenz
zone

Bottom
Heavy
Infiltrate

Infiltration
Of
adnexal
structures

